IMAGES OF THE PITUITARY

Bilateral Cerebral Aneurysms Impinging on the Pituitary

THEODORE C. FRIEDMAN AND HRAYR SHAHINIAN

Division of Endocrinology, Metabolism, and Molecular Medicine, Charles R. Drew University (T.C.F), Los Angeles, CA, 90059 and Skull Base Institute, Cedars-Sinai Medical Center (H.S.), Los Angeles, CA 90048

Address correspondence and reprint requests to: Theodore C. Friedman, M.D., Ph.D., Charles R. Drew University, Division of Endocrinology, 1731 E. 120th. St., Los Angeles, CA 90059, Tel (310) 668-5197; Fax (323) 563-9324, Email: tefriedm@cdrewu.edu (electronic reprints will be sent by email).

A 41-year-old female presented with buzzing in her head, insomnia, fatigue, depression, decreased libido and irregular periods. Partial hypopituitarism was suspected and laboratory evaluation revealed low normal IGF-1 of 135 ng/dL (118-298 ng/dL) with normal thyroid and cortisol axes. An arginine-GHRH stimulation test of growth hormone (GH) revealed peak GH by RIA of 5.2 ng/mL {normal > 9 ng/mL (1)}. A dynamic pituitary MRI (Panel A) revealed a left cavernous carotid aneurysm, impinging upon the left side of the anterior pituitary. A cerebral angiogram demonstrated a 3 mm cavernous aneurysm in the right carotid artery (Panel B) and a 7 mm cavernous aneurysm in the left carotid artery (Panel C). Because there

was no intradural extension, surgery was not indicated and the patient was instructed to maintain strict blood pressure control. She was started on recombinant human GH with improvement in energy and sleep.

Cerebral aneurysms impinging on the pituitary have been reported to cause partial or total hypopituitarism (2-4). Growth hormone is the most frequent deficient of the pituitary hormones in patients with pituitary disease (5). We believe this is the first report of isolated growth hormone deficiency arising from bilateral cerebral aneurysms impinging on the pituitary. In a patient with symptoms of growth hormone deficiency or hypopituitarism as well as symptoms suggestive of a cerebral aneurysm (buzzing in head), appropriate imaging with MRI and/or cerebral angiogram is recommend.

Acknowledgments

T.C.F. is supported by a Center of Clinical Research Excellence grant (U54 RR14616-01) and an NICHD Reproductive Center of Excellence (U54 HD41748) to Charles R. Drew University of Medicine & Sciences.

References

- 1. Aimaretti G, Corneli G, Razzore P, Bellone S, Baffoni C, Arvat E, Camanni F, Ghigo E Comparison between insulin-induced hypoglycemia and growth hormone (GH)-releasing hormone + arginine as provocative tests for the diagnosis of GH deficiency in adults. *J Clin Endocrinol Metab* 1998; 83:1615-8.
- 2. Heshmati HM, Fatourechi V, Dagam SA, Piepgras DG Hypopituitarism caused by intrasellar aneurysms. *Mayo Clin Proc* 2001; 76:789-93.
- 3. Vernet M, Rapenne T, Beaurain J, Verges B, Combes JC, Freysz M, Heshmati HM, Fatourechi V, Dagam SA, Piepgras DG Hypopituitarism after surgical clipping of a ruptured cerebral aneurysm. *Crit Care Med* 2001; 29:2220-2.

- 4. Bihan H, Krivitzky A, Cohen R, Vernet M, Rapenne T, Beaurain J, Verges B, Combes JC, Freysz M, Heshmati HM, Fatourechi V, Dagam SA, Piepgras DG [Anterior pituitary insufficiency caused by bilateral carotid artery aneurysms]. *Presse Med* 2002; 31:211-3.
- 5. Melmed S, Kleinberg D Amterior Pituitary. In: Larsen PR, Kronenberg HM, Melmed S, Polonsky KS (eds) Williams Textbook of Endocrinology, 10th ed. Saunders, Philadelphia, pp 177-279 2003.

Figure Legend

FIG.1. A dynamic pituitary MRI (Panel A) revealed a left cavernous carotid aneurysm, impinging upon the left side of the anterior pituitary. A cerebral angiogram demonstrated a 3 mm cavernous aneurysm in the right carotid artery (Panel B) and a 7 mm cavernous aneurysm in the left carotid artery (Panel C).

A. Dynamic Pituitary MRI



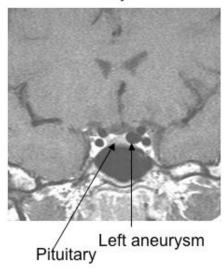

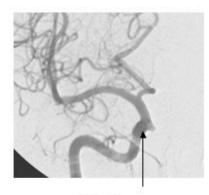

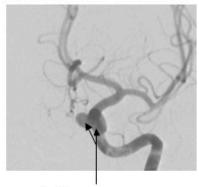

Right aneurysm

Left aneurysm